

Behandlungspatenschaft: Capitex GmbH

Patient: Noor Ali / Bangladesh

Übernahme folgender Behandlung:

21-Dec-2022

Primary Lip (Cheiloplasty)/
Nose Unilateral Repair
(Partial or Complete)

Dr. M Mazharul Haque



Date of photo taken: December 2022

Patient ID: 55342
Gender: Male
Date of birth: 23-Aug-2022
City/Province: Pabna / Pabna
Country: BANGLADESH
No. of Sibling: 1
Activity father: Service
Activity mother: Home maker

Diagnosis: Cleft Lip: Incomplete (Left)
Left sided incomplete cleft lip and cleft
alveolus

Treating Institution: Cleft Bangladesh - Dr. Mohammad Mazharul Haque

Date	Service	Treating Person	Details
21-Dec-2022	Single Intervention	Dr. M Mazharul Haque	Primary Lip (Cheiloplasty)/ Nose Unilateral Repair (Partial or Complete)

Single Intervention dated 21-Dec-2022

Frontal
Pre-operative



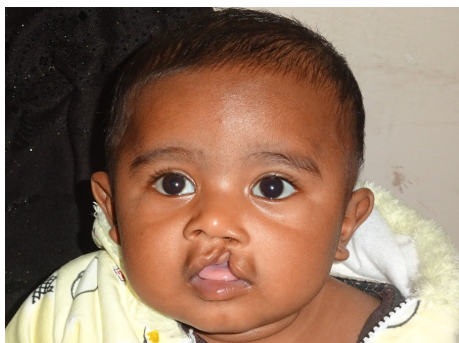

Date: 21-Dec-2022

Post-operative



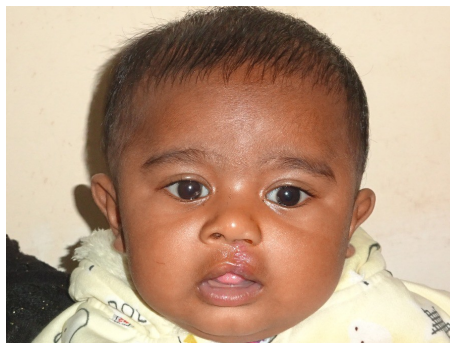

Date: 02-Jan-2023

Intra-oral
Pre-operative



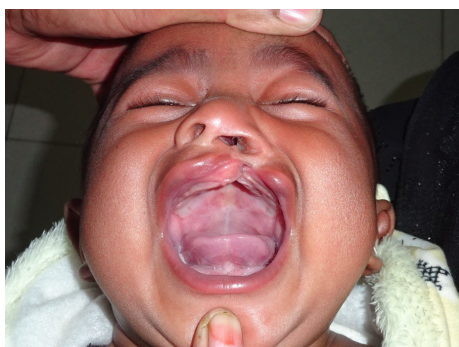

Date: 21-Dec-2022

Post-operative



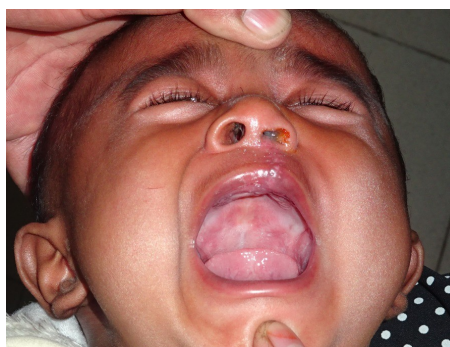

Date: 02-Jan-2023

Sideway
Pre-operative



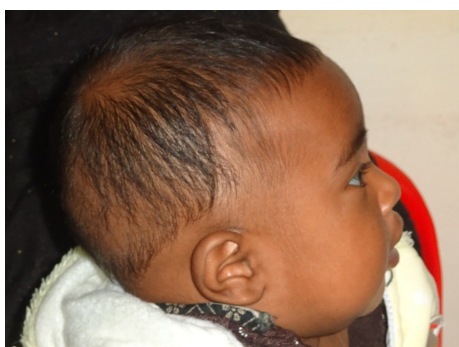

Date: 21-Dec-2022

Post-operative



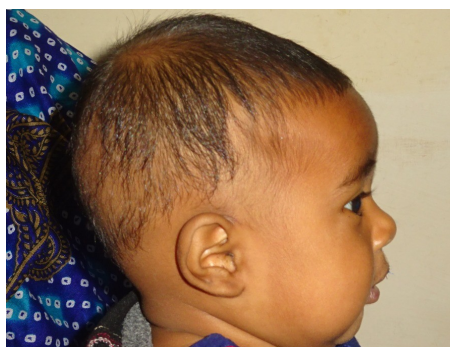

Date: 22-Dec-2022